|                                                                                                                       |                                                                                                                                        |                                                                                                                                                                                                            |  |
|-----------------------------------------------------------------------------------------------------------------------|----------------------------------------------------------------------------------------------------------------------------------------|------------------------------------------------------------------------------------------------------------------------------------------------------------------------------------------------------------|--|
|                                       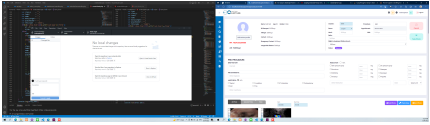 | <b>โรงพยาบาลมหาราชนครราชสีมา</b><br><b>49 Changphuak Rd, Nai muang, Muang</b><br><b>Nakhon Ratchasima, Nakhon</b><br><b>Ratchasima</b> | <b>HN TEST20230228    AN</b><br><b>ชื่อ นายtest test</b><br><b>อายุ 10                      วันเกิด 01-01-2013</b><br><b>วันที่เข้ารับบริการ 28-02-2023</b><br><b>Allergy</b><br><b>RIGHT TO TREATMENT</b> |  |
| <b>หน่วยส่องกล้องทางเดินอาหาร</b><br><b>Digestive Endoscopy Department</b><br><b>Digestive Endoscopy Report (EGD)</b> |                                                                                                                                        |                                                                                                                                                                                                            |  |



[5]



[6]



[7]



[8]



[9]



[10]



[11]



[12]

Signature\_\_\_\_\_พญ.ณิชา อีรากร

Reported by EndoCapture  
NV9-FM-MCI-225